



OPEN ACCESS

Department of Respiration,
Jinhua Municipal Central
Hospital, Jinhua, China

Correspondence to

Dan Zhu;
zhudan4252@sina.com

CY and LZ contributed equally.

CY and LZ are joint first authors.

Received 17 April 2024

Accepted 1 August 2024

Published Online First

16 October 2024

Pulmonary infection caused by *Talaromyces amestolkiae*

Chiqing Ying , Lvjun Zhang, Xuehang Jin, Hui Chen, Dan Zhu

A 38-year-old woman was admitted for uterine fibroid surgery. A routine preoperative CT chest scan identified bilateral patchy, high-density shadows, with unclear boundaries, more evident in the upper lobes (figure 1A). She had no respiratory symptoms, such as coughing or expectoration, and was an office worker with allergies to seafood and mango. She denied having comorbidities including diabetes, renal disease, liver disease, malignancy or HIV. In March 2023, she received cefuroxime anti-infective treatment during her hospitalisation for gynaecological surgery and did not continue antibiotics after discharge. Six months later, in November 2023, a follow-up CT chest revealed radiographic progression of bilateral upper lobe changes (figure 1B). Despite being asymptomatic, she was prescribed moxifloxacin at the outpatient clinic for presumed bilateral bacterial pneumonia. A subsequent CT chest a week later showed no noticeable improvement in her lung condition. Therefore, she was hospitalised for further examination to determine the cause of the lung infection. During her

hospitalisation, the results of her routine laboratory tests, including HIV test, blood routine test, hyper-sensitive C reactive protein, sputum culture and sputum acid-fast bacilli test, were all in the normal range. Bronchoscopy revealed moderate mucus in the bilateral bronchi, and the results of the broncho-alveolar lavage fluid (BALF) culture, virus screening and other tests were also normal. The result of BALF metagenomic next-generation sequencing (mNGS) showed a high abundance and sequence number of *Talaromyces amestolkiae* (figure 2). On discharge, she was prescribed voriconazole to be taken orally at a dosage of 200 mg every 12 hours. However, following 6 weeks of treatment, she developed an allergic rash, necessitating the discontinuation of voriconazole. She did not receive further courses in antimicrobial therapy. After 2 months, the CT chest showed significant improvement in her lung condition (figure 1C). Four months later, the lesions in her lungs were completely resolved (figure 1D).

The genus *Talaromyces* was introduced in 1955. It is worth noting that while *Talaromyces* is

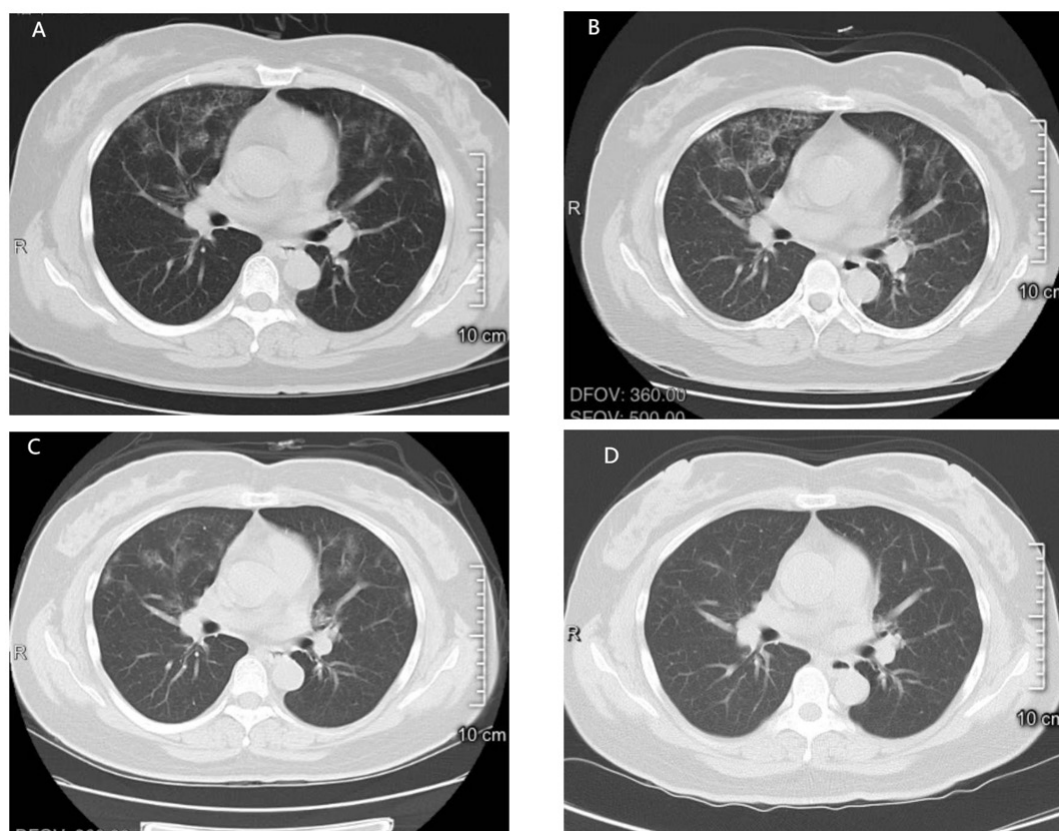

Figure 1 (A) Chest CT performed during hospitalisation for uterine fibroid surgery. (B) The chest CT taken 1 week before admission suggested lesion progression. (C) Chest CT performed 2 months after receiving voriconazole treatment. (D) Chest CT performed 4 months after receiving voriconazole treatment.



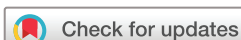

© Author(s) (or their employer(s)) 2025. Re-use permitted under CC BY-NC. No commercial re-use. See rights and permissions. Published by BMJ Group.

To cite: Ying C, Zhang L, Jin X, et al. *Thorax* 2025;**80**:49–50.



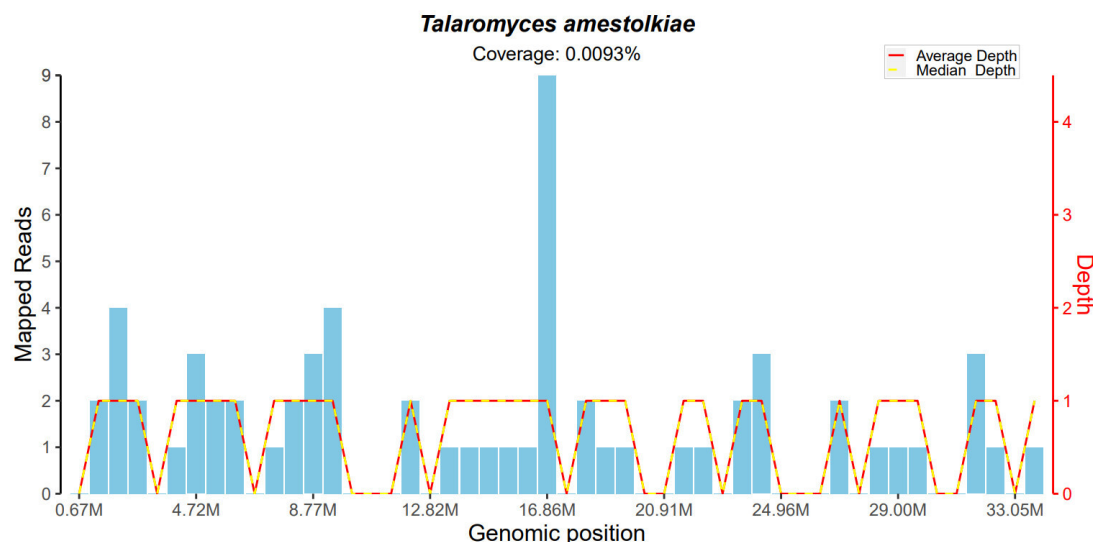

Figure 2 The results of metagenomic next-generation sequencing.

distributed worldwide, the clinical issues it causes are primarily concentrated in Southeast Asia.¹ *T. amestolkiae*, first found in 2012, is present in indoor dust, air, soil and the lungs of cystic fibrosis patients.² Currently, the understanding of *T. amestolkiae* is quite limited. Diagnosis of *T. amestolkiae* infection mainly relies on traditional methods such as microbial culture, microscopy and PCR. Experience in treating *T. amestolkiae* infections is scarce. A previous published case of pulmonary *T. amestolkiae* infection in a patient with acute lymphoblastic leukaemia was successfully treated with voriconazole, indicating that this may be an effective therapeutic drug.³

The patient is noteworthy, as she lacks any known immune deficiencies, challenging the conventional understanding that *Talaromyces* infections predominantly affect immunocompromised individuals. The detection of *T. amestolkiae* in her BALF through mNGS, coupled with her response to antifungal therapy, underscores the fact that even individuals with normal immune functionality can develop lung infections caused by *T. amestolkiae*. In conclusion, our case demonstrates that immunocompetent individuals can develop pulmonary *T. amestolkiae* infection and treatment with voriconazole can be effective.

Acknowledgements We would like to express our gratitude to Dr Shuo Li, medical staff of Precision Medicine Center in Affiliated Jinhua Hospital and Key Laboratory of Digital Technology in Medical Diagnostics of Zhejiang Province in Dian Diagnostics Group. Additionally, we extend our gratitude to Professor Hua Zhou from the First Affiliated Hospital, Zhejiang University School of Medicine for his guidance on our article.

Contributors XJ was responsible for conceiving the original idea for the

manuscript. CY and LZ wrote the paper. HC and DZ supervised the work. CY carried out the imaging. CY explained and administered the patient consent form. DZ is the guarantor of the paper.

Funding The authors have not declared a specific grant for this research from any funding agency in the public, commercial or not-for-profit sectors.

Competing interests None declared.

Patient consent for publication Obtained.

Ethics approval This study involves human participants and was approved by the Ethics Committee of Jinhua Municipal Central Hospital. The approval number is 2024-97. Participants gave informed consent to participate in the study before taking part.

Provenance and peer review Not commissioned; externally peer reviewed.

Open access This is an open access article distributed in accordance with the Creative Commons Attribution Non Commercial (CC BY-NC 4.0) license, which permits others to distribute, remix, adapt, build upon this work non-commercially, and license their derivative works on different terms, provided the original work is properly cited, appropriate credit is given, any changes made indicated, and the use is non-commercial. See: <http://creativecommons.org/licenses/by-nc/4.0/>.

ORCID iD

Chiqing Ying <http://orcid.org/0000-0002-8883-9569>

REFERENCES

- Wang L-A, Chuang Y-C, Yeh T-K, et al. *Talaromyces amestolkiae* Infection in an AIDS Patient with Cryptococcal Meningitis. *J Fungi (Basel)* 2023;9:932.
- de Almeida OGG, Capizzani CP da C, Tonani L, et al. The Lung Microbiome of Three Young Brazilian Patients With Cystic Fibrosis Colonized by Fungi. *Front Cell Infect Microbiol* 2020;10:598938.
- Villanueva-Lozano H, Treviño-Rangel R de J, Renpenning-Carrasco EW, et al. Successful treatment of *Talaromyces amestolkiae* pulmonary infection with voriconazole in an acute lymphoblastic leukemia patient. *J Infect Chemother* 2017;23:400–2.